

Arthritis of the Base of the Thumb

What is it?

In a normal joint, cartilage covers the end of the bones and allows them to move smoothly and painlessly against one another. In osteoarthritis (or degenerative arthritis) the cartilage layer wears out, resulting in direct contact between the bones. In the hand, the second most common joint to develop osteoarthritis is the joint at the base of the thumb. The thumb basal joint, also known as the carpometacarpal (CMC) joint, is a specialized saddle-shaped joint that is formed by a small wrist bone (trapezium) and the first of the three bones of the thumb (metacarpal). The specialized shape of this joint allows the thumb its wide range of movement—up and down, across the palm, and the ability to pinch with the fingers (see Figure 1).

Who gets it?

Arthritis at the base of the thumb is more common in women and usually starts after age 40. The cause of this form of arthritis is unknown in most cases. Past injuries to the joint, such as fractures or severe sprains, and generalized joint laxity may increase the chances of developing this form of arthritis at a younger age.

What are the symptoms and signs?

The most common symptom of thumb basal joint arthritis is a deep, aching pain at the base of the thumb. The pain is often worsened with activities that involve pinch, including opening jars, turning door knobs or keys, and writing. As the disease progresses, patients may experience pain at rest and at night, and patients often note loss of pinch



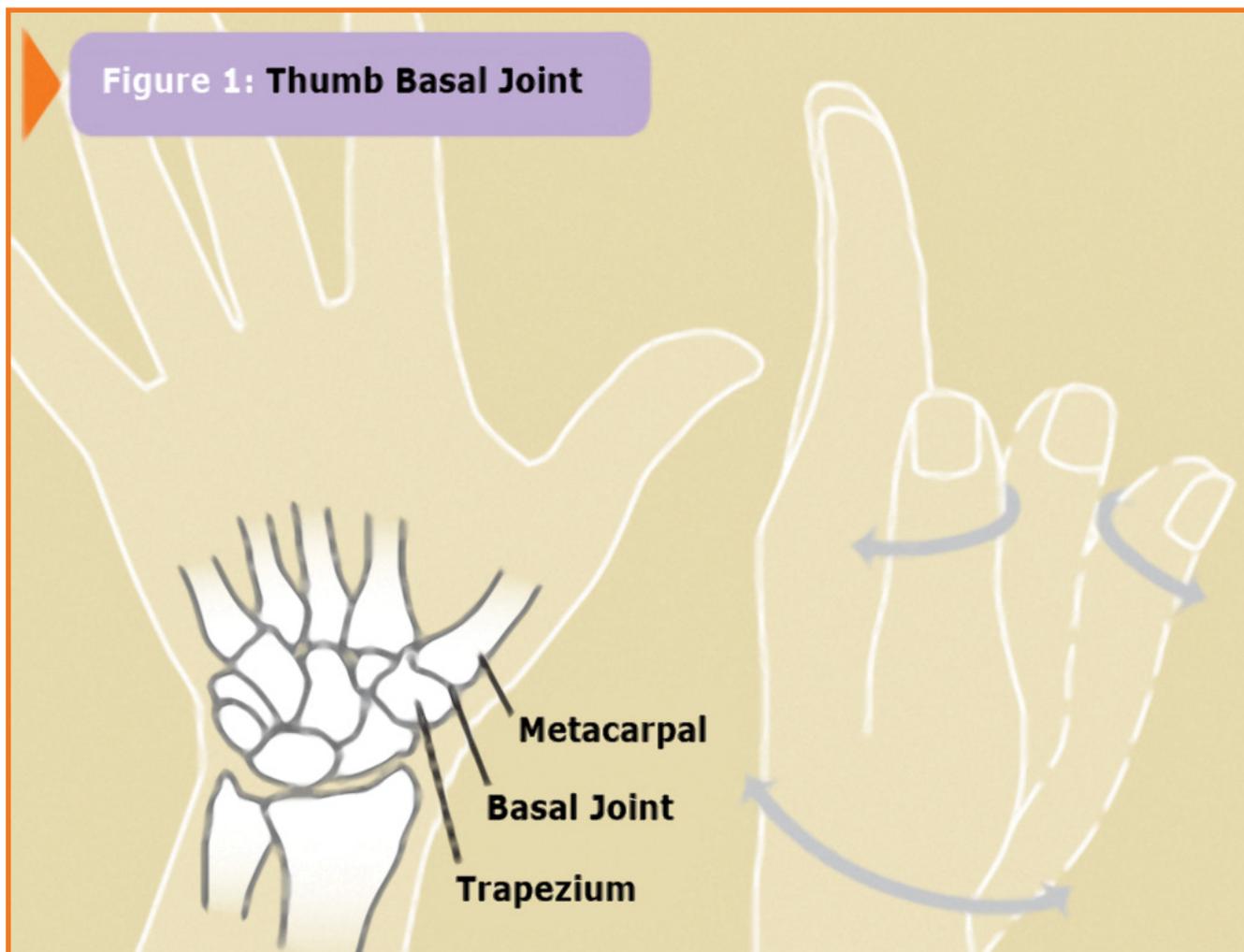

and grip strength. In severe cases, progressive destruction and malalignment of the joint occurs and a bump develops at the base of the thumb, which is caused by the thumb metacarpal moving out of position in relation to the trapezium. At this point, thumb motion becomes limited and the space between the thumb and index finger narrows, making pinch activities difficult (see Figure 2). The next joint up may hyper-extend to compensate.

How is the diagnosis made?

The appearance of the thumb and the location of the pain are usually very helpful in identifying this condition. Applying longitudinal pressure along the thumb and twisting or grinding the basal joint is also helpful in reproducing symptoms (see Figure 3). Although x-rays help confirm the diagnosis, symptom severity often does not correlate directly with the joint's appearance on the x-ray.

What are the treatment options?

Less severe thumb arthritis will usually respond to non-surgical care. Pain medication, topical agents, splinting, and limited corticosteroid injections may help alleviate pain. A hand therapist might provide a variety of rigid and non-rigid splints to support the thumb during activities.

Patients with advanced arthritis or who do not respond to non-surgical treatment may be candidates for surgical reconstruction. A variety of surgical techniques are available that can successfully reduce or eliminate pain and improve thumb position and function. A consultation with your treating surgeon can help decide the best options for you (see Figure 4).

Figure 2: In severe cases, the thumb collapses into the palm, causing a zig-zag deformity.



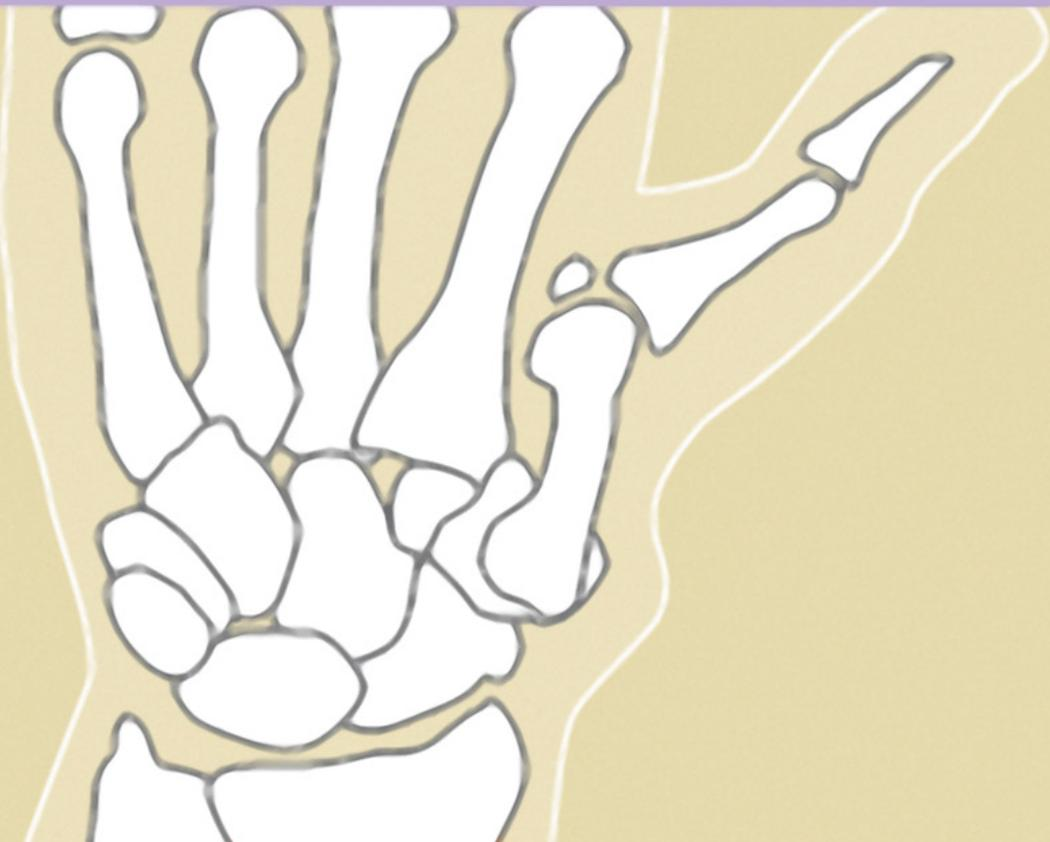

Figure 3: Grind Test



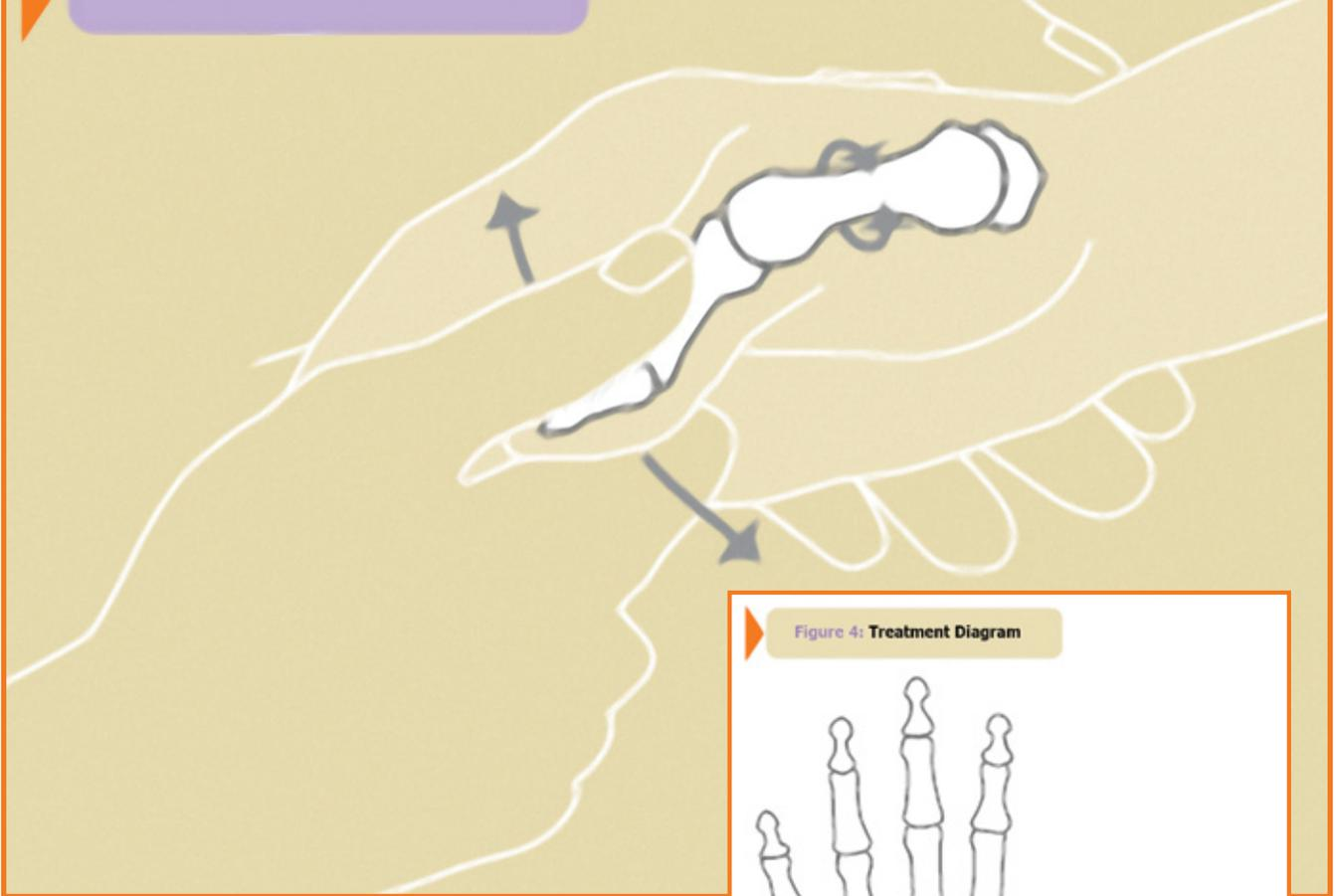

Figure 4: Treatment Diagram



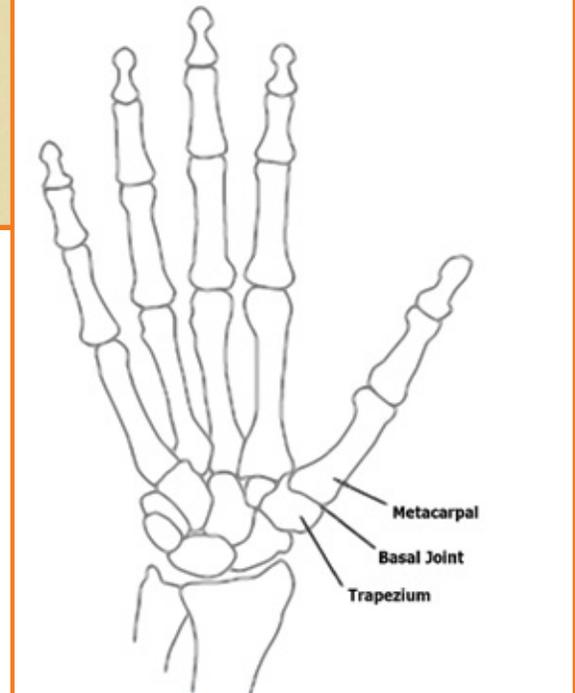

• Copyright © 2009 - iHealthSpot, Inc. - www.iHealthSpot.com

This information is intended for educational and informational purposes only. It should not be used in place of an individual consultation or examination or replace the advice of your health care professional and should not be relied upon to determine diagnosis or course of treatment.

For more information on this and other health-related issues, please visit
vermontorthoclinic.org



VERMONT ORTHOPAEDIC CLINIC
3 Albert Cree Drive, Rutland, VT 05701
802.775.2937 • 800.625.2937